



PATIENT PRESENTING CLINICAL SIGNS

Cookie Oles History: Constipation – treated with enemas.

SPECIES Physical Examination: N/A.

Feline Urinalysis: N/A.

CBC: N/A.

BREED Serum Biochemistry: N/A.

DSH Radiographic Findings: Possible narrowing of the distal colon distally to the constipation.

SEX

FS

ULTRASONOGRAPHIC EXAMINATION OF THE ABDOMEN

Age *Urinary System*

1½ years Full urinary bladder with a normal thickness and appearance of the wall. Normal anechoic urine with no sediment or uroliths evident.

WEIGHT

Normal trigone area, proximal urethra (0.3 cm), and iliac blood vessels.

Normal iliac lymph nodes. Ureters not visualized.

INTERPRETED BY

Normal renal size (both 4.1 cm), echogenic appearance, cortico-medullary differentiation, pelvis, and capsule.

Reproductive System

N/A

Remo Lobetti, BVSc,
MMedVet (Med), PhD, Dipl.
ECVIM

IMAGING PERFORMED BY

Adrenal Glands

Sonya Myers, DVM

Normal shape, echogenic appearance, position, and size. Left 0.45 cm, right 0.44 cm.

HOSPITAL NAME

Spleen

Oviedo Veterinary Care and
Emergency

Normal size (0.9 cm) and echogenic appearance. Smooth homogenous parenchyma, regular curvilinear capsule, and normal vasculature. No evidence of inflammatory, neoplastic, infarction, or infiltrative changes noted.

REFERRING VET

Liver

Dr Megaly

Normal size, echogenic appearance, portal markings, and regular curvilinear capsule. No nodules or masses evident. Full gall bladder containing normal anechoic bile. Normal thickness and echogenic appearance of the gall bladder wall. Normal bile duct (0.2 cm).

INVOICE

303466

Gastrointestinal

DATE

10/7/22

Normal appearance of the stomach, duodenum, small intestine, ileo-cecal junction, and colon with no loss of layering, normal wall thickness (duodenum 0.24 cm, jejunum 0.15 cm, colon 0.27cm) and peristaltic activity, and no distension of the lumen. Large amount of fecal material within the colon.



PATIENT *Pancreas*

Cookie Oles Normal size (0.4 cm) and echogenic appearance. Regular capsule. Normal echogenic appearance of the mesentery and fat surrounding the pancreas.

SPECIES *Free Abdomen*

Feline Normal mesenteric lymph nodes (1.5 cm).
Small amount of acellular ascites.

BREED

DSH

ULTRASONOGRAPHIC FINDINGS

SEX

Primary Findings:

FS

- Constipation.

Age

Secondary Findings:

1½ years

- Ascites.

WEIGHT

INTERPRETATION OF THE FINDINGS & FURTHER RECOMMENDATIONS

In essence a normal ultrasound examination of the abdomen.

INTERPRETED BY

The appearance of the colon is consistent with the history with no obvious etiology evident on this ultrasound such as stenosis or wall pathology.

The ascites can be ascribed to the constipation.

Remo Lobetti, BVSc,
MMedVet (Med), PhD, Dipl.
ECVIM

IMAGING PERFORMED BY

Sonya Myers, DVM

HOSPITAL NAME

Oviedo Veterinary Care and
Emergency

REFERRING VET

Dr Megaly

INVOICE

303466

DATE

10/7/22



PATIENT IMAGES

Cookie Oles

Colon

SPECIES

Feline

BREED

DSH

SEX

FS

Age

1½ years

WEIGHT

INTERPRETED BY

Remo Lobetti, BVSc,
 MMedVet (Med), PhD, Dipl.
 ECVIM

IMAGING PERFORMED BY

Sonya Myers, DVM

HOSPITAL NAME

Oviedo Veterinary Care and
 Emergency

REFERRING VET

Dr Megaly

INVOICE

303466

DATE

10/7/22



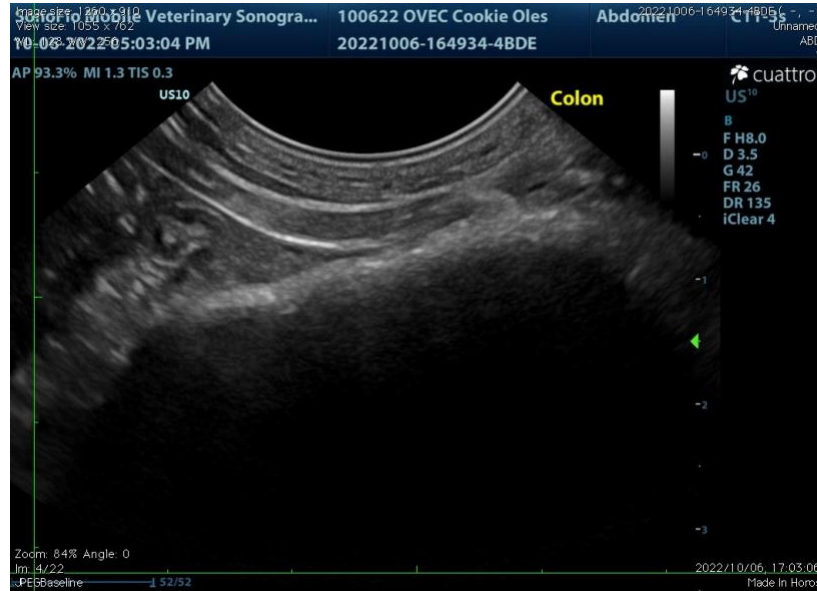

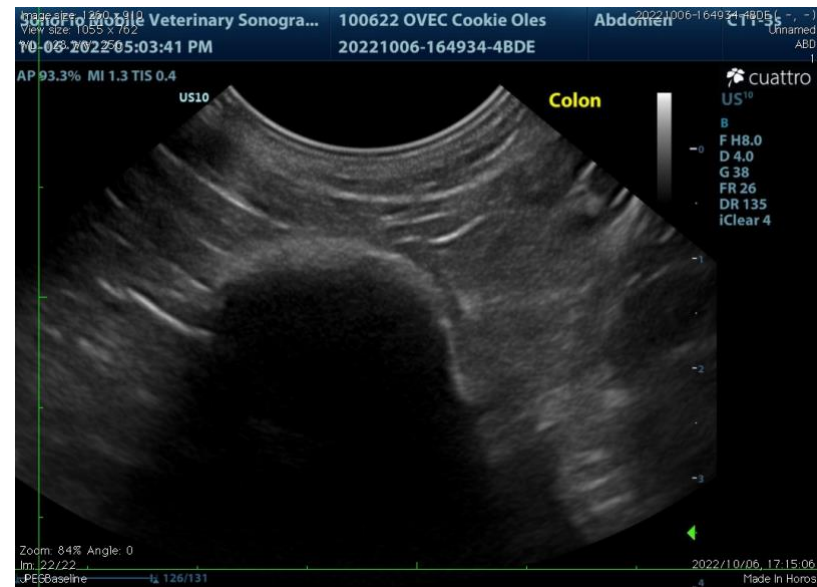

The information and recommendations provided are based on the images presented by the referring veterinarian. No evaluation can be communicated regarding pathology that was not visible in the image/video clips provided.

Thank you for this referral. If the clinical or image interpretation does not parallel your findings or if I can be of any further assistance, please contact me.

Remo Lobetti, BVSc, MMedVet (Med), PhD, Dipl. ECVIM (Internal Medicine)
rlobetti@mweb.co.za